Anaphylaxis Due to Methylprednisolone

MC Moreno Escobosa, S Cruz Granados, MC Moya Quesada, J Amat López

Department of Allergology, Hospital Torrecárdenas, Almería, Spain

Key words: Methylprednisolone. Corticosteroids. Intradermal skin test. Anaphylaxis. Hypersensitivity.

Palabras clave: Metilprednisolona. Corticosteroides. Prueba cutánea intradérmica. Anafilaxia. Hipersensibilidad.

Corticosteroids are widely used in the treatment of a large number of diseases, because of their efficacy as antiinflammatory and immunosuppressive agents. The most frequent allergic reaction to corticosteroids is allergic contact dermatitis, occurring in 2.9%-4.1% of cases [1]. Adverse reactions due to corticosteroid hypersensitivity, including anaphylaxis (first described in 1974 [2]), angioedema [3], urticaria, generalized cutaneous eruption, and severe bronchospasm [4] occur in 0.3% in cases involving systemic administration [1]. Although anaphylaxis is not a frequent adverse effect of corticosteroid treatment, its diagnosis is very important due to the widespread use of these drugs in a variety of diseases [1,2,4-6].

A 32-year-old woman undergoing immunotherapy for treatment of allergic seasonal rhinoconjunctivitis and asthma due to pollen sensitization, suffered from ocular pruritus, lacrimation, conjunctival erythema, chest tightness, and shortness of breath 60-90 minutes after her last vaccine dose. She was admitted to the emergency department and treated with parenteral methylprednisolone hemisuccinate. Fifteen minutes later, she experienced cutaneous pruritus and generalized erythema, and her asthma attack worsened.

Three years later, she was referred to our department for assessment. Skin prick tests were performed with a panel of aeroallergens, and positive reactions were observed exclusively to pollens.

Intradermal skin test (IST) with methylprednisolone (10 mg/mL) was negative at 20 and 60 minutes. As hypersensitivity due to corticosteroids is not frequent, we decided to do a challenge test the same day to confirm whether methylprednisolone was tolerated by the patient. Intramuscular challenge was carried out with 10 mg of methylprednisolone hemisuccinate. Ten minutes later, she experienced pruritus in the pharynx, eyes, and nose, dry cough, and hives on both arms. Furthermore, having performed IST 90 minutes earlier, a reaction was observed that grew to 15×20 mm. The patient was treated with intramuscular epinephrin.

Based on these observations, we decided to determine whether any other corticosteroids could be tolerated. Accordingly, we carried out ISTs with betamethasone (4 mg/mL), hydrocortisone (10 mg/mL), triamcinolone (20 mg/mL), and paramethasone (20 mg/mL), with negative results in all cases. Intramuscular challenge was performed with betamethasone (4 mg), hydrocortisone (200 mg), and paramethasone (40 mg), all of which yielded negative results. Controlled oral challenges were carried out with prednisone (30 mg) and deflazacort (30 mg), again with negative results. Excipients (monosodium and disodium phosphate) were excluded because they had been tolerated by the patient in other drugs.

Comaish [7] described a patient who had episodes of hives after oral and intra-articular corticosteroids, and IST was positive at 3 hours or later for prednisolone acetate, prednisone, and hydrocortisone. Our patient's IST was probably negative at the beginning due to the immunosuppressant effect of corticosteroids. The drugs would inhibit the effect of immunoglobulin (Ig) E on mast cells and the release of cytokines, leading to negative or delayed response in cutaneous tests [8]. We therefore suggest that it would be useful to do another test with a reading at 90 minutes.

We may also speculate that the amount of methylprednisolone hemisuccinate used for IST was so small that its capacity to efficiently bind arginine and guanidine groups on human serum albumin was lost [2,9]. The intramuscular challenge provided higher levels of hemisuccinate, which would lead to the formation of steroid-protein conjugates in plasma or skin, thereby converting the steroid hapten into a complete antigen and allowing the steroid molecule to be presented to the immune cells and provoking a positive IST result [9,10].

In conclusion, we describe a case of IgE-mediated anaphylaxis due to methylprednisolone, confirmed by IST and intramuscular challenge. Our results indicate that it would be useful to read IST results at 90 minutes to detect a possible immunosuppressant effect and perhaps to increase the amount of methylprednisolone hemisuccinate used. Patients should be tested with other steroid preparations to identify a corticosteroid that could be used therapeutically.

References

- Montoro J, Valero A, Serra-Baldrich E, Amat P, Lluch M, Malet A. Anaphylaxis to paramethasone with tolerance to other corticosteroids. Allergy. 2000;55(2):197-8.
- Mendelson LM, Meltzer EO, Hamburger RN. Anaphylaxis-like reactions to corticosteroid therapy. J Allergy Clin Immunol. 1974;54(3):125-31.
- Compalati E, Guerra L, Rogkakou A, Zanella C, Scordamaglia A, Passalacqua G. Angioedema after administration of methylprednisolone to treat drug allergy. Allergy. 2007; 62:1346-8.

- Fernández S, Reaño M, Vives R, Borja J, Daroca P, Canto G, Rodríguez J. 6-methylprednisolone-induced bronchospasm. Allergy. 1997;52:780-782.
- Karsh J, Yang WH. An anaphylactic reaction to intra-articular triamcinolone: a case report and review of the literature. Ann Allergy Asthma Immunol. 2003;90:254-8.
- Burgdorff T, Venemalm L, Vogt T, Landthaler M, Stolz W. IgE-mediated anaphylactic reaction induced by succinate ester of methylprednisolone. Ann Allergy Asthma Immunol. 2002;89:425-8.
- Comaish S. A case of hypersensitivity to corticosteroids. Br J Dermatol. 1969; 81:919.
- Muñoz Bellido FJ, Lázaro Sastre M. Corticosteroides. In: Peláez Hernández A, Dávila González IJ, editors. Tratado de Alergología. Tomo I. Ergon; 2007.p:279-304.
- Cheam H, Butani L. Imunoglobulin E-mediated reactions to corticosteroids. Current Allergy and Asthma Reports. 2005;5:22-7.
- Ventura MT, Calogiuri GF, Matino MG, Dagnello M, Buquicchio R, Foti C, Di Corato R. Alternative glucocorticoids for use in cases of adverse reaction to systemic glucocorticoids: a study on 10 patients. British Journal of Dermatology. 2003;148:139-41.

Manuscript received April 6, 2008; accepted for publication May 7, 2008.

M. Carmen Moreno Escobosa Department of Allergology Hospital Torrecárdenas Paraje Torrecárdenas, s/n 04009 Almería, Spain E-mail: moreno.escobosa@terra.es

Exposure of Grass Pollen to Volatile Organic Compounds Enhances Skin Prick Test Reactivity

J Huss-Marp,^{1,2} K Brockow,^{1,2} U Darsow,^{1,2} F Pfab,^{1,2} U Krämer,³ J Ring,² H Behrendt¹

¹ZAUM – Center for Allergy and Environment, Division of Environmental Dermatology and Allergy, Helmholtz Center Munich / Technische Universität München, Munich, Germany

²Department of Dermatology and Allergy Biederstein, Technische Universität München, Munich, Germany ³Institut für Umweltmedizinische Forschung (IUF) at Heinrich-Heine University, Düsseldorf, Germany

Key words: Grass pollen. Volatile organic compounds. Sulfur dioxide. Laser Doppler imaging.

Palabras clave: Polen de gramíneas. Componentes orgánicos volátiles. Dióxido sulfúrico. Imagen láser dopler.

Air pollution as a result of the combustion of fossil fuels is considered to be an important factor promoting the increase in allergic airway diseases [1,2]. In addition to effects on the respiratory system in asthmatics, traffic-related pollutants have been shown to interact directly with pollen grains, enhancing the release of pollen-associated lipid mediators (PALMs) in vitro [3]. PALMs are bioactive lipid mediators with similarities to leukotrienes (proinflammatory PALM_{LTB4}) and prostaglandins (immunomodulatory PALM_{PGE2}) liberated by pollen [4].

The aim of this study was to investigate the effect of volatile organic compounds (VOCs), sulfur dioxide (SO_2) , and synthetic air on grass pollen (*Phleum pratense* L.) allergenicity as measured in vivo by skin prick tests (SPT) in patients with grass pollen allergy using microdialysis and laser Doppler imaging.

Pollen samples were exposed for 18 hours at 50% relative humidity to the VOCs toluene/m-xylene (1:3; 125 mg/m³), SO_{2} (13 mg/m³), or synthetic air in a specially constructed exposure chamber [5]. Concentrations of both toluene/mxylene and SO₂ exceeding the levels in heavily polluted urban areas were chosen to represent a worst case scenario [6.7]. The exposure levels used in the study were selected based on occupational exposure limits for the substances in Germany (MAK values) [8]. For toluene/m-xylene the concentration was chosen to be 5-fold lower than the MAK value and, thus, frequently encountered in the workplace environment, while the SO₂ concentration was 10-fold higher, to represent heavy air pollution previously prevalent in the vicinity of industrial combustion processes in Eastern Europe [8]. The exposure chamber operates as a fluidized bed reactor and allows exposure of pollen to gaseous pollutants under airborne "physiological" conditions in a dose-dependent and timedependent fashion [3].

After exposure of the pollen to VOCs, SO₂, or synthetic air, aqueous extracts were prepared (10 mg/mL pollen) and Phl p 5 and PALMs were measured by enzyme-linked immunosorbent assay. In the extracts, the substances Phl p 5, PALM_{PGE2}, and PALM_{LTB4} were measurable at the following concentrations after exposure to VOCs, SO₂, and synthetic air: Phl p 5 (36.9 µg/mL, 19.03 µg/mL, and 31.9 µg/mL, respectively), PALM_{PGE2} (685.8 pg/mL, 612.8 pg/mL, and 421.6 pg/mL, respectively), and PALM_{LTB4} (285.7 pg/ml, 1097.2 pg/mL, and 191.7 pg/mL, respectively). In addition, pollen grains were analyzed by light microscopy and no changes were detected after exposure.

Subsequently, skin prick tests were performed on the volar surface of the forearms with these extracts in 10 patients with allergic rhinoconjunctivitis to grass pollen (7 female, 3 male; mean [SD] age, 28.6 [6.3] years). At each test field, microdialysis probes were implanted and total protein and tryptase content were measured [9]. Additionally, the blood flow in the area of the SPT was recorded every 15 minutes by laser Doppler imaging (Moor Instruments, Axminster, Devon, UK) [9]. Since the skin blood-flow data showed a log normal distribution, further analysis was performed after log transformation of the data. The variable used for analysis was the difference in reaction between the exposure condition and the corresponding control condition at an equivalent time point.

Skin blood flow was significantly enhanced by extracts of toluene/m-xylene-exposed pollen 60 minutes after SPT (P < .05; Figure). No such effect was seen for SO₂ exposure or for protein content and tryptase in the microdialysate.

165

P < 05

105

Time, min

Figure. Increase in relative skin blood flow after skin prick test with grass pollen extracts

exposed to toluene/m-xylene (125 mg/m³) compared to extracts from grass pollen exposed to synthetic air in 10 patients with grass pollen allergy. Skin blood flow was increased

significantly compared to control 60 minutes after skin prick test (+17.8%; 95% confidence

interval, 0.5% - 38.1%; P<.05). Data are shown as geometric means of relative change;

120

125

150



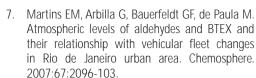

- 8. Deutsche Forschungsgemeinschaft. List of MAK and BAT values. Maximum concentrations and biological tolerance values at the workplace. Wiley-VCH. 2008.
- Klede M, Schmitz H, Goen T, Fartasch M, Drexler H, Schmelz M. Transcutaneous penetration of toluene in rat skin a microdialysis study. Exp Dermatol. 2005;14:103-8.
- Huss-Marp J, Eberlein-Konig B, Breuer K, Mair S, Ansel A, Darsow U, Kramer U, Mayer E, Ring J, Behrendt H. Influence of short-term exposure to airborne Der p 1 and volatile organic compounds on skin barrier function and dermal blood flow in patients with atopic eczema and healthy individuals. Clin Exp Allergy. 2006;36:338-45.

In this study, pollen exposed to VOCs released elevated levels of Phl p 5 and PALMs, and led to an increased skin blood flow after SPT. Taking into consideration the capacity of VOCs to disturb membranes [10], exposure to toluene/mxylene may lead to impairment of the pollen exine and intine and subsequently to increased release of the aforementioned substances. Our results indicate a possible enhancement of the inflammatory potency of pollen after VOC exposure and support the concept that adjuvant factors from the human environment might contribute to the manifestation of allergic diseases.

References

- 1. Saxon A, Diaz-Sanchez D. Air pollution and allergy: you are what you breathe. Nat Immunol. 2005;6:223-6.
- Heinrich J, Wichmann HE. Traffic related pollutants in Europe and their effect on allergic disease. Curr Opin Allergy Clin Immunol. 2004;4:341-8.
- Behrendt H, Kasche A, Ebner von Eschenbach C, Risse U, Huss-Marp J, Ring J. Secretion of proinflammatory eicosanoid-like substances precedes allergen release from pollen grains in the initiation of allergic sensitization. Int Arch Allergy Immunol. 2001;124:121-5.
- Plötz SG, Traidl-Hoffmann C, Feussner I, Kasche A, Feser A, Ring J, Jakob T, Behrendt H. Chemotaxis and activation of human peripheral blood eosinophils induced by pollen-associated lipid mediators. J Allergy Clin Immunol. 2004;113:1152-60.
- Risse U, Tomczok J, Huss-Marp J, Darsow U, Behrendt H. Healthrelated interaction between airborne particulate matter and aeroallergens (pollen). J Areosol Sci. 2000;31 Suppl 1:S27-8.
- Ito K, Thurston GD, Hayes C, Lippmann M. Associations of London, England, daily mortality with particulate matter, sulfur dioxide, and acidic aerosol pollution. Arch Environ Health. 1993;48:213-20.

Manuscript received April 25, 2008; accepted for publication May 13, 2008.

Dr Johannes Huss-Marp

ZAUM - Center for Allergy and Environment Helmholtz Center Munich/Technische Universität München Biedersteinerstr, 29 D-80802 Munich Germany E-mail: huss-marp@lrz.tum.de

An Extremely Painful Fracture of the Metacarpus

A Puiggròs Casas, ¹ F Bové Martí, ¹ M Cucurell Palomas, ² E Nogués Antich, ² C Jou Torras³

¹ Allergy Unit, Hospital d'Igualada, Consorci Sanitari de l'Anoia, Igualada, Spain

² Dermatology Unit, Hospital d'Igualada, Consorci Sanitari de l'Anoia, Igualada, Spain

³ Pediatrics Service, Hospital d'Igualada, Consorci Sanitari de l'Anoia, Igualada, Spain

Key words: Plaster. Contact dermatitis. Colophony.

Palabras clave: Vendaje. Dermatitis de contacto. Colofonia.

Contact dermatitis is a common skin problem and includes all adverse cutaneous reactions (immunologic or not) that result from direct contact between an exogenous agent and the surface of the skin [1]. Today, there are more than 85 000 chemicals in the world and almost any substance can be an irritant. More than 3 700 substances have been identified as contact allergens.

15

1.4

1.3

1.2

0.9

0.8

0

0.6

0.5

15

whiskers show 95% confidence interval.

Relative Dermal Blood Flow

Implantation of

microdialysis membranes

SPT

Although contact dermatitis is rare during the first years of life, its incidence increases in teenagers, mainly because of fashion trends such as body piercing, henna tattoos, cosmetics, and skin painting.

We report the case of an 11-year-old girl who attended the emergency room with pain in her right hand after an accidental fall. She was diagnosed with fracture of the fifth metacarpal bone and her hand was immobilized with a plaster cast. She returned to the emergency room 48 hours later complaining of increased pain. The orthopedic surgeon refused to remove the plaster cast in case the fracture had not yet healed. She was discharged with the recommendation of analgesic treatment and rest for a week. The girl returned to the emergency room 2 days later demanding to have the cast removed because the pain had become unbearable. When the doctor removed the dressing he observed erythema, edema, and swelling of the hand and right wrist where the bandage (containing Leucoplast, Tensoban, and Tensoplast) was in contact with her skin (Figure, A). The acute phase resolved with topical corticosteroids and oral antihistamines and the patient was referred to the allergy unit.

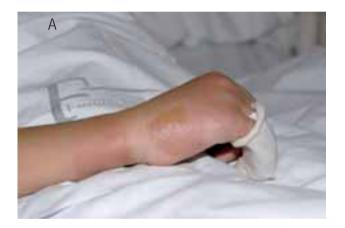



Figure. A, Acute lesion 24 hours after the dressing was removed; B, Patch test at 96 hours after application.

Patch testing was performed 2 months later using the standard series of the GEIDC (Grupo Español Investigación Dermatitis de Contacto [Spanish Contact Dermatitis Research Group]) and the products used for the dressing (Leucoplast,

Tensoban, and Tensoplast). Test results were assessed at 48 and 96 hours and were positive for colophony (++), cobalt (+), Leucoplast (++), and Tensoplast (++) (Figure, B).

Our case is interesting for 2 reasons: first the patient was young and contact dermatitis is not common in childhood; and second, although in most medical equipment the replacement of colophony and rubber components (previous related causes) by acrylic polymers has reduced the frequency of contact dermatitis, isolated reactions similar to those experienced by our patient are still described.

Derived from pine trees, colophony is a complex mixture [2]. Unmodified colophony consists of about 90% resin acids. The remaining 10% consists of terpenes, terpene alcohols, sesquiterpene and diterpene hydrocarbons, aldehydes, and alcohols.

Colophony is still widely used, so there are many sources of contact. Unmodified colophony is used in solder fluids, cosmetics (such as depilatory products, soaps, hair spray, hair gel, and nail polish), cutting fluids, insulation material, and adhesives [3]. Hypersensitivity to colophony is more common in professions such as musician, furniture maker, and house painter, because of the direct use of this resin. In a health care setting, colophony allergy may also be observed as a result of reactions to adhesive in skin sutures, adhesive tapes, and sealant in dental prostheses.

There are few studies on the prevalence of allergy to colophony, which stands at between 1% and 3.6%, with the result that the allergen is already part of the standard patch test [4,5].

In summary, we report a case of allergic contact dermatitis due to an uncommon but ubiquitous allergen. Some of the products used in daily clinical practice can cause allergic contact dermatitis and should therefore be borne in mind. Testing for these products is easy, noninvasive, and very informative.

Acknowledgments

We would like to thank Isabel Minguell and Oscar Alcalde for reviewing the English version of the manuscript.

References

- Beltrani VS, Bernstein IL, Cohen DE, Fonacier L. Contact dermatitis: a practice parameter. Ann Allergy Asthma Immunol. 2006 Sep;97(3 Suppl 2):S1-38.
- Downs AM, Sansom JE. Colophony allergy: a review. Contact Dermatitis. 1999;41:305-10.
- Kalberg AT, Boman A, Nilsson JL. Hydrogenation reduces the allergenicity of colophony (rosin). Contact Dermatitis. 1988;19:22-9.
- Wohrl S, Hemmer W, Focke M, Gotz M, Jarisch R. The significance of fragrance mix, balsam of Peru, colophony and propolis as screening tools in the detection of fragrance allergy. Br J Dermatol. 2001;145:268-73.
- G. Gastaminza, D. Muñoz Lejarazu, M.V. Garcia-Gallardo. Dermatitis de contacto. Principales grupos de contactantes. In:

Peláez Hernández A, Dávila González I.J. editores. Tratado de Alergología, Tomo II. Majadahonda (Madrid). Ediciones Ergon 2007. p.1123-41.

Manuscript received April 7, 2008; accepted for publication April 17, 2008.

Anna Puiggròs Casas

Allergy Unit Hospital d'Igualada, Consorci Sanitari de l'Anoia Avinguda Catalunya, 11 08700 Igualada, Spain E-mail: 36447apc@comb.es

Antigenic and Allergenic Differences Between Green and Mature Tomatoes

A Ferrer,¹ AJ Huertas,² CH Larramendi,³ JA Pagán,⁴ J Bartra,⁵ JL García-Abujeta,³ C Andreu,¹ JR Lavín,⁶ MA López Matas,⁷ E Fernández-Caldas,⁷ J Carnés⁷

¹ Allergy Unit, Hospital de la Vega Baja, Orihuela, Spain

² Allergy Service, Hospital Santa María del Rosell, Cartagena, Spain

³ Allergy Unit, Hospital Marina Baixa, Villajoyosa, Spain and Centro de Especialidades Foietes, Benidorm, Spain

⁴ Allergy Unit, Hospital Virgen de la Arrixaca, Murcia, Spain

⁵ Allergy Unit, Hospital Clinic de Barcelona, Barcelona, Spain

⁶ Allergy Service, Hospital General Básico de la Defensa, Valencia, Spain

⁷ Research & Development Department, Laboratorios LETI SL, Tres Cantos, Spain

Key words: Tomato allergy. Ripening. Food allergens. Protein content.

Palabras clave: Alergia a tomate. Maduración. Alérgenos alimentarios. Contenido proteico.

Protein content in fruits increases with ripening and decreases when maturity is reached, thus affecting allergenicity [1,2]. The ripening process is accompanied by quick changes in metabolism and chemical composition, mainly with respect to carbohydrates and proteins [3]. This preliminary study analyzes the immunochemical differences between immature tomatoes and red ripe tomatoes and evaluates their in vitro allergenicity.

Two different tomato peel extracts were prepared following a previously described methodology [4,5]. These were extract A, orchard-cultivated immature green tomatoes that are unsuitable for human consumption, and extract B, ripe Canario tomatoes in optimal conditions for human consumption obtained from a local market. The protein content, measured using the Lowry-Biuret method, was 231.97 μ g/mg of freeze-dried material

for extract A and 99.30 μ g for extract B. The protein profile was analyzed by sodium dodecyl sulfate polyacrylamide gel electrophoresis and silver stained. Specific immunoglobulin (Ig) E to both extracts was measured by direct enzyme-linked immunosorbent assay (ELISA) using a tomato-positive pool of sera (CAP with tomato peel extract = 13.7 kU/L) and the individual sera of 12 Spanish subjects with a positive skin prick test to tomato peel extract (6 male, 6 female; 25 [SD, 7] years old). They were all sensitized to pollens, mainly *Artemisia* and *Salsola*, and 9 were sensitized to other fruits. Six had oral allergy syndrome with tomato, 1 had urticaria with tomato, and 5 were symptom-free with tomato. The allergenic profile was determined by immunoblotting. Inhibition studies were conducted using ELISA and immunoblotting [4].

The protein profile of both extracts showed significant differences (Figure, A). Three tomato allergens—Lyc e 1 (14 kDa), Lyc e 2 (50 kDa), and Lyc e 3 (6 kDa)—and other important proteins of 25 kDa and 31 kDa were observed in both cases but were clearly visible in extract A. Other bands visible in extract A, were not identified in extract B. Different bands with a molecular weight of 9, 15, 31, 46, 50, 60, and 68 kDa showed IgE binding capacity with higher intensity in extract A (Figure, B). Extract A showed higher levels of specific IgE (0.46 OD; range, 0.1-1.41) than extract B (0.34 OD; range, 0.022-1.114) (P < .01, paired *t* test; normality test = 0.189). ELISA inhibition demonstrated that extract A was more potent than extract B (the amount of protein needed to reach the 50% inhibition point was 0.16 µg for extract A and

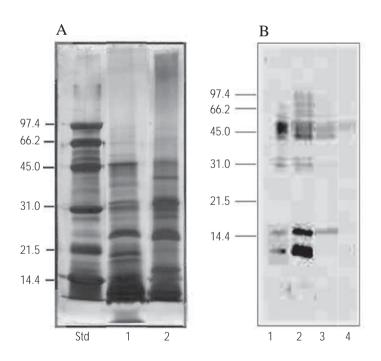

Figure. A, Protein profile of both tomato extracts: Lane 1, green tomato extract; lane 2, mature tomato extract. B, Immunoblot inhibition: Lane 1, extract B (no inhibition); Lane 2, extract A (no inhibition); Lane 3, extract A (inhibition with extract B); Lane 4, extract B (inhibition with extract A).

2.03 µg for extract B). Immunoblotting inhibition experiments demonstrated a higher capacity for inhibition with immature tomatoes. Extract A inhibited nearly all extract B and only soft bands with high molecular weights were visible. Extract A was partially inhibited with extract B. A band of 15 kDa and other bands with high molecular weights were still clearly visible (Figure, B). A band of 46 kDa, which could correspond to polygalacturonase, was more evident in extract B. In fact, the final concentration of polygalacturonase increases significantly during the ripening process (which is regulated by LTPs [5]), and is probably the only allergen whose concentration increases during ripening [6]. Our results are consistent with those of Kondo [7], who has also studied the allergenicity of tomatoes at different maturation points, even if this was not the main focus of the study. Accordingly, in our study, the concentration of the other allergens decreased significantly during maturation.

Although other factors may also affect allergenicity, several studies have found similar results, demonstrating that the maturation process modifies the protein concentration, thus affecting the final protein/allergen composition of the extracts [1-3,8].

Studies with a greater number of variables, as well as further in vivo and in vitro analyses, are needed to elucidate the clinical relevance of these changes and to determine the factors involved in the variability of allergenicity.

References

- Brenna OV, Pastorello EA, Farioli L, Pravettoni V, Pompei C. Presence of allergenic proteins in different peach (Prunus persica) cultivars and dependence of their content on fruit ripening. J Agric Food Chem. 2004;52(26):7997-8000.
- Hsieh LS, Moos M, Lin Y. Characterization of apple 18 and 31 kd allergens by microsequencing and evaluation of their content during storage and ripening. J Allergy Clin Immunol. 1995;96(6 Pt 1):960-70.
- Faurobert M, Mihr C, Bertin N, Pawlowski T, Negroni L, Sommerer N, Causse M. Major proteome variations associated with cherry tomato pericarp development and ripening. Plant Physiol. 2007;143(3):1327-46.
- Ferrer A, Carnés J, Gallego MT, Andreu C, Fernández-Caldas E. Characterization and improvement of apple extracts for the diagnosis of apple IgE-mediated allergy. Ann Allergy Asthma Immunol. 2005;95(5):462-7.
- Larramendi CH, Ferrer A, Huertas AJ, García-Abujeta JL, Andreu C, Tella R, Cerdà MT, Bartra J, Lavín JR, Pagán JA, López-Matas MA, Fernández-Caldas E, Carnés J. Sensitization to tomato peel and pulp extracts in the Mediterranean Coast of Spain: prevalence and co-sensitization with aeroallergens. Clin Exp Allergy. 2008;38(1):169-77.
- Tomassen MM, Barrett DM, van der Valk HC, Woltering EJ. Isolation and characterization of a tomato non-specific lipid transfer protein involved in polygalacturonase-mediated pectin degradation. J Exp Bot. 2007;58(5):1151-60.
- Kitagawa M, Moriyama T, Ito H, Ozasa S, Adachi A, Yasuda J, Ookura T, Inakuma T, Kasumi T, Ishiguro Y, Ito Y. Reduction of allergenic proteins by the effect of the ripening inhibitor (rin)

mutant gene in an F1 hybrid of the rin mutant tomato. Biosci Biotechnol Biochem. 2006;70(5):1227-33.

8. Kondo Y, Urisu A, Tokuda R. Identification and characterization of the allergens in the tomato fruit by immunoblotting. Int Arch Allergy Immunol 2001;126(4):294-9.

Manuscript received October 30, 2007; accepted for publication April 3, 2008.

Jerónimo Carnés

Laboratorios LETI, S.L. Calle del Sol, 5 28760 Tres Cantos (Madrid) Spain E-mail: jcarnes@leti.com

IgE-Mediated Cereal Allergy and Latent Celiac Disease

JA Torres,¹ J Sastre,¹ M de las Heras,¹ J Cuesta¹ M Lombardero,² Ledesma A²

¹ Allergy Department, Fundación Jiménez Díaz, Madrid, Spain

² ALK-Abelló, Madrid, Spain

Key words: Celiac disease. Cereal Allergy. Corn flakes. Lipid transfer protein (LTP). Alpha-amylase inhibitors.

Palabras clave: Enfermedad celíaca. Alergia a los cereales. Hojuelas de maíz. Proteínas trasportadoras de lípidos. Inhibidores de la alfa amilasa.

Dietary intake of cereals can cause 2 distinct immunologically mediated diseases with gastrointestinal manifestations, celiac disease, and immunoglobulin (Ig) Emediated food allergy. The pathogenic mechanisms underlying these diseases are different [1] and the coexistence of both diseases seems to be rare [2].

A 4-year-old girl complained of episodes of abdominal pain, gastric fullness, flatulence, and vomiting immediately after intake of foods containing wheat and/or rye. Nevertheless, she did not present any symptoms when she ate oatmeal and a brand of corn flakes made of wheat and corn.

These symptoms started when she was 8 months old. She did not present diarrhea, steatorrhea, weight loss, or failure to thrive. She did not have any relative with a history of celiac disease.

Skin prick tests (mm) were positive for grass pollen (5), palm profilin (5), purified native Tri a 14 (wheat lipid transfer protein) (5), and gliadin (6). They were also positive to wheat (6), barley (4), rye (5), oats (4), rice (5), and corn (4) (ALK-Abelló, Madrid, Spain). A prick-prick test for corn flakes was negative.

Open oral food challenges were negative to corn flakes made of wheat and to soy shake, oatmeal, and rice.

Single-blind placebo-controlled oral food challenge with

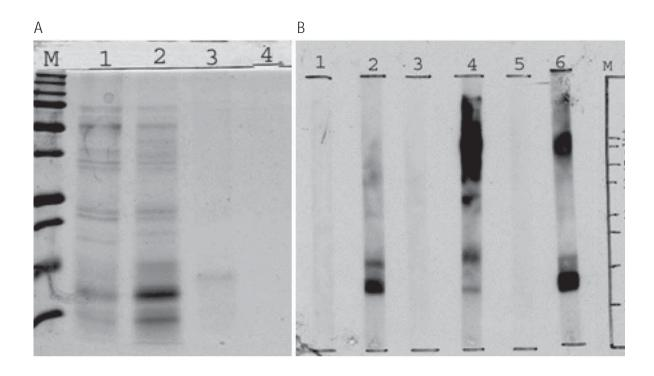

Figure. A. Sodium dodecyl sulphate polyacrylamide gel electrophoresis and Coomassie blue-staining of the oat extract $100 \,\mu$ L (lane 1) and $300 \,\mu$ L (lane 2). Com flakes extract $100 \,\mu$ L (lane 3) and $10 \,\mu$ L (lane 4). Molecular mass markers are indicated (10,15,20,25,37,50,75,100,150, and 250 kDa). B, IgE-immunodetection of the corn flakes extract (lanes 1 and 2), oat extract (lanes 3 and 4), and gliadin extract (lanes 5 and 6). Negative controls with buffer are shown in odd lanes. Molecular mass markers are indicated.

wheat flour mixed with cooked rice induced nausea, abdominal pain, and vomiting 30 minutes after ingestion.

Blood cell count, biochemistry, and Ig determinations were normal. Total serum IgE was 604 IU/mL. Values for specific IgE (Phadia-CAP, Uppsala, Sweden) in kU_A/L were as follows: wheat gluten (14.6), oat (8.37), soy (0.93), rice (0.65), rye (15.3), barley (15.1), malt (24.5), corn (1.8), rBet v 2 (1.7), and Phl p 12 (1.4). Specific IgE (ADVIA-Centaur, Bayer Diagnosis, Germany) to CM3/CM16 (cereal alpha-amylase inhibitors) was 5.30 kU_A/L.

Specific antitissue transglutaminase IgA (anti-tTG) and antigliadin autoantibodies (AGAs) were elevated in the patient's serum (anti-tTG, 629.5; AGAs, 8.1) and in her mother's serum (anti-tTG, 25.5; AGAs, 1.5). The HLA-DQ2 haplotype was detected in both the patient and her mother.

Upper endoscopic examination showed a normal esophagus and stomach, and erythematous duodenal mucosa with slight atrophy. Duodenal biopsies revealed normal mucosa, with slight infiltration of plasma cells and intraepithelial lymphocytes. No eosinophils were observed.

Sodium dodecyl sulphate polyacrylamide gel electrophoresis under nonreducing conditions of the corn flakes and oats extracts are shown in the Figure (A). IgE-immunodetection of corn flakes, oats extract, and gliadin with the patient's serum is shown in the Figure (B). An IgE-binding band of around 14 kDa, which may correspond to the cereal alpha-amylase inhibitors, was detected in all extracts. An ongoing gluten-free diet was recommended while the patient remained asymptomatic. Six months later, there was a moderate reduction in anti-tTG antibody levels (anti-tTG, 447).

The allergens implicated in this case seem to correspond to amylase/trypsin inhibitor subunits, which were present in all 3-protein fractions of raw and cooked wheat, as well as LTP (Tri a 14). These allergens are the most commonly involved in wheat IgE-mediated food allergy in European patients [3]. In baker's asthma, the amylase/trypsin inhibitor family is also an important allergen together with thioredoxins, peroxidases, prolamins, and LTP (Tri a 14) [4].

Celiac disease is a type of intolerance to the gluten found in several cereals. HLA-DQ2 or HLA-DQ8 is present in 95% of patients. Anti-tTG IgA autoantibodies have 93% sensitivity and 94% specificity in the diagnosis. However, the definitive diagnosis is histologic. The celiac-like intestinal antibody pattern and a high intraepithelial lymphocyte count of the intestinal mucosa may be markers of latent gluten-sensitive enteropathy; some of these patients are clinically glutensensitive in the absence of enteropathy [5].

Our patient presented serologic evidence and an HLA haplotype compatible with celiac disease. However, the histological features found did not totally diagnose celiac disease. This could be due to cereal avoidance when the biopsy was performed. Therefore, this presentation could correspond to latent gluten-sensitive enteropathy [5]. In summary, the patient presented an IgE-mediated allergy to cereals and latent celiac disease.

Acknowledgments

Prof. Gabriel Salcedo for providing nTri a 14. Dr. Domingo Barber for cereal alpha-amylase determinations.

References

- Constantin C, Huber WD, Granditsh G, Weghofer M, Valenta R. Different profiles of wheat antigens are recognised by patients suffering from coeliac and IgE-mediated food allergy. Int Arch Allergy Immunol. 2005 Nov;138(3):257-66.
- Rasanen L, Lehto M, Turjanmaa K, Savolainen J, Reunala T. Allergy to ingested cereals in atopic children. Allergy. 1994 Dec;49(10):871-6.
- Pastorello EA, Farioli L, Conti A, Pravettoni V, Bonomi S, Iametti S, Fortunato D, Scibilia J, Bindslev-Jensen C, Ballmer-Weber B, Robino AM, Ortolani C. Wheat IgE-mediated food allergy

in European patients: alpha-amylase inhibitors, lipid transfer proteins and low-molecular-weight glutenins. Allergenic molecules recognized by double-blind, placebo-controlled food challenge. Int Arch Allergy Immunol. 2007;144:10-22.

- Palacin A, Quirce S, Armentia A, Fernandez-Nieto M, Pacios LF, Asensio T, Sastre J, Diaz-Perales A, Salcedo G. Wheat lipid transfer protein is a major allergen associated with baker's asthma. J Allergy Clin Immunol 2007; 120:1132-8
- Arranz E, Ferguson A. Intestinal antibody of celiac disease: occurrence in patients with normal jejunal biopsy histology. Gastroenterology 1993 May; 104(5):1263-72.

Manuscript received February 11, 2007; accepted for publication May 7, 2008.

José Alberto Torres Hernández

Department of Allergy Fundación Jiménez Díaz Madrid, Spain E-mail: jath09@yahoo.com

Addendum

"Coexistence of Asthma and Allergic Rhinitis in Adult Patients Attending Allergy Clinics: ONEAIR Study" A Navarro, A Valero, B Juliá, S Quirce *J Investig Allergol Clin Immunol* 2008; Vol. 18(4): 233-238.

The authors wish to thank the 170 Spanish allergists who participated in the ONEAIR study.